

TLY001: Lymphoma Tumour Tissue Microarray

43 cases/46 cores, include pathology diagnosis.

Description

Product code	TLY001
Cases	43
Row number	10
Column number	5
Core diameter	0.6 mm
Thickness	4 µm
Tissue array type	FFPE
Species	Human
Application	- Immunohistochemistry - In situ hybridization - Fluorescent in situ hybridization - Terminal deoxynucleotidyl transferase dUTP nick-end labelling (TUNEL) analysis - In situ polymerase chain reaction (In situ PCR)
Notes	- Storage temperature : 4°C - Shipping temperature : Ambient

TMA map:



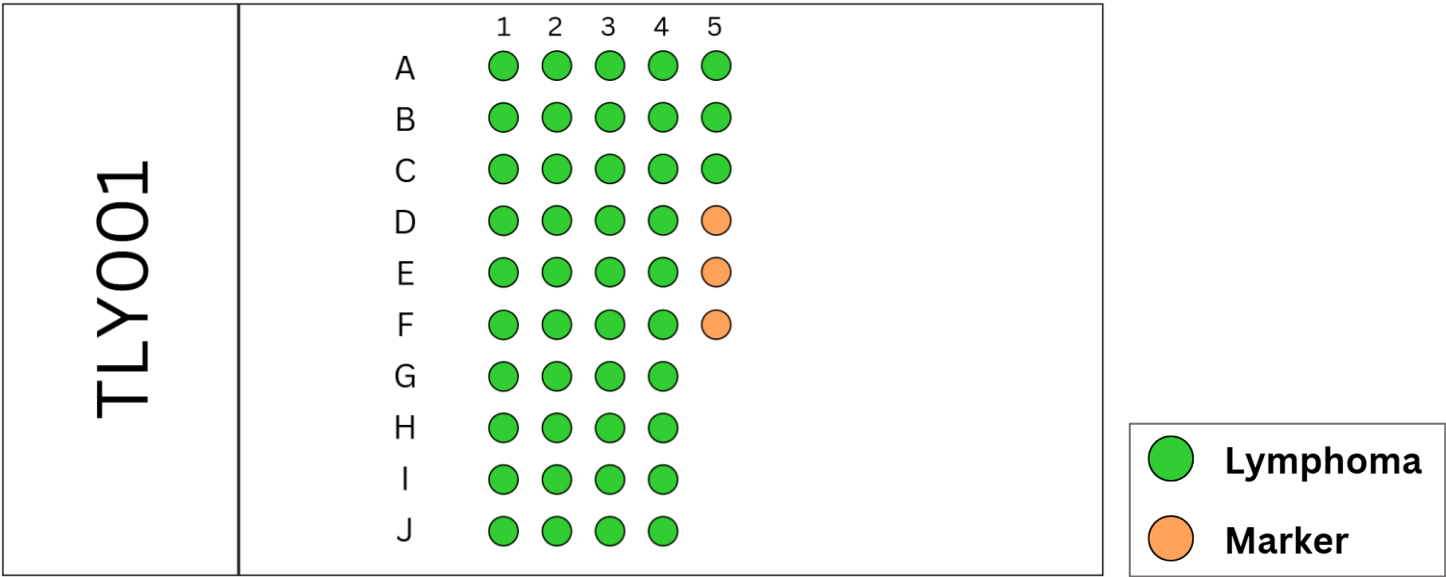

Position	Age	Gender	Pathology diagnosis	Type
A1	76	F	T-cell non-Hodgkin's lymphoma of lymph node	Malignant
A2	74	M	Diffuse B-cell non-Hodgkin's lymphoma of colon	Malignant
A3	80	M	Diffuse T-cell non-Hodgkin's lymphoma of colon	Malignant
A4	61	F	Diffuse B-cell non-Hodgkin's lymphoma of parotid gland	Malignant
A5	66	M	Diffuse B-cell non-Hodgkin's lymphoma of ileum	Malignant
B1	69	M	Diffuse B-cell non-Hodgkin's lymphoma of the testis	Malignant
B2	48	M	Diffuse B-cell non-Hodgkin's lymphoma of the colon	Malignant
B3	55	M	Diffuse large B-cell non-Hodgkin's lymphoma of the larynx	Malignant
B4	24	F	Mixed cellularity Hodgkin's lymphoma of lymph node	Malignant
B5	56	F	Follicular non-Hodgkin's lymphoma of submandibular lymph nodes	Malignant
C1	55	F	Diffuse large B-cell non-Hodgkin's lymphoma of retroperitoneum	Malignant
C2	56	F	Follicular non-Hodgkin's lymphoma of cervical lymph node	Malignant
C3	24	F	Nodular sclerosis Hodgkin's lymphoma of cervical lymph node	Malignant
C4	57	M	T-cell Hodgkin's lymphoma of cervical lymph node	Malignant
C5	13	M	Nodular sclerosis Hodgkin's lymphoma of cervical lymph node	Malignant
D1	43	F	Large B-cell non-Hodgkin's lymphoma of tonsil	Malignant
D2	74	M	Follicular non-Hodgkin's lymphoma of cervical lymph node	Malignant
D3	82	F	Diffuse large B-cell non-Hodgkin's lymphoma of axilla lymph node	Malignant
D4	50	M	Diffuse large B-cell non-Hodgkin's lymphoma of cervical lymph node	Malignant
D5	MARKER			
E1	55	M	Diffuse large B-cell non-Hodgkin's lymphoma of submandibular lymph node, with predominantly interfollicular growth pattern	Malignant
E2	52	F	Diffuse B-cell non-Hodgkin's lymphoma of caecum	Malignant
E3	60	M	Diffuse large B-cell non-Hodgkin's lymphoma of right groin lymph node	Malignant
E4	45	M	Follicular non-Hodgkin's lymphoma of cervical lymph node	Malignant
E5	MARKER			
F1	65	F	Follicular non-Hodgkin's lymphoma of cervical lymph node	Malignant
F2	47	M	Diffuse large B-cell non-Hodgkin's lymphoma of the thyroid gland	Malignant
F3	27	F	Nodular sclerosis Hodgkin's Lymphoma of supraclavicular lymph node	Malignant
F4	37	M	Diffuse B-cell non-Hodgkin's lymphoma of duodenum	Malignant
F5	MARKER			
G1	60	M	Follicular non-Hodgkin's lymphoma of cervical lymph node	Malignant

G2	38	M	Diffuse large B-cell non-Hodgkin's lymphoma of cervical lymph node	Malignant
G3	63	M	Diffuse B-cell non-Hodgkin's lymphoma of tongue base	Malignant
G4	42	F	Diffuse B-cell non-Hodgkin's lymphoma of caecum	Malignant
H1	65	M	Diffuse B-cell non-Hodgkin's lymphoma of inguinal lymph node	Malignant
H2	59	M	Angioimmunoblastic T-cell non-Hodgkin's lymphoma of lymph node	Malignant
H3	60	F	Follicular non-Hodgkin's lymphoma of cervical lymph node	Malignant
H4	63	F	Diffuse B-cell non-Hodgkin's lymphoma of stomach	Malignant
I1	67	F	Diffuse large B-cell non-Hodgkin's lymphoma of right groin lymph node	Malignant
I2	18	M	Nodular sclerosis Hodgkin's Lymphoma of cervical lymph node	Malignant
I3	46	M	Diffuse B-cell non-Hodgkin's lymphoma of testis	Malignant
I4	39	F	Multiple myeloma	Malignant
J1	19	M	Nodular sclerosis Hodgkin's lymphoma of supraclavicular lymph node	Malignant
J2	43	F	Follicular non-Hodgkin's lymphoma of tonsil	Malignant
J3	68	M	Follicular large B-cell non-Hodgkin's lymphoma of supraclavicular lymph node	Malignant
J4	52	M	Diffuse B-cell non-Hodgkin's lymphoma of ileum	Malignant